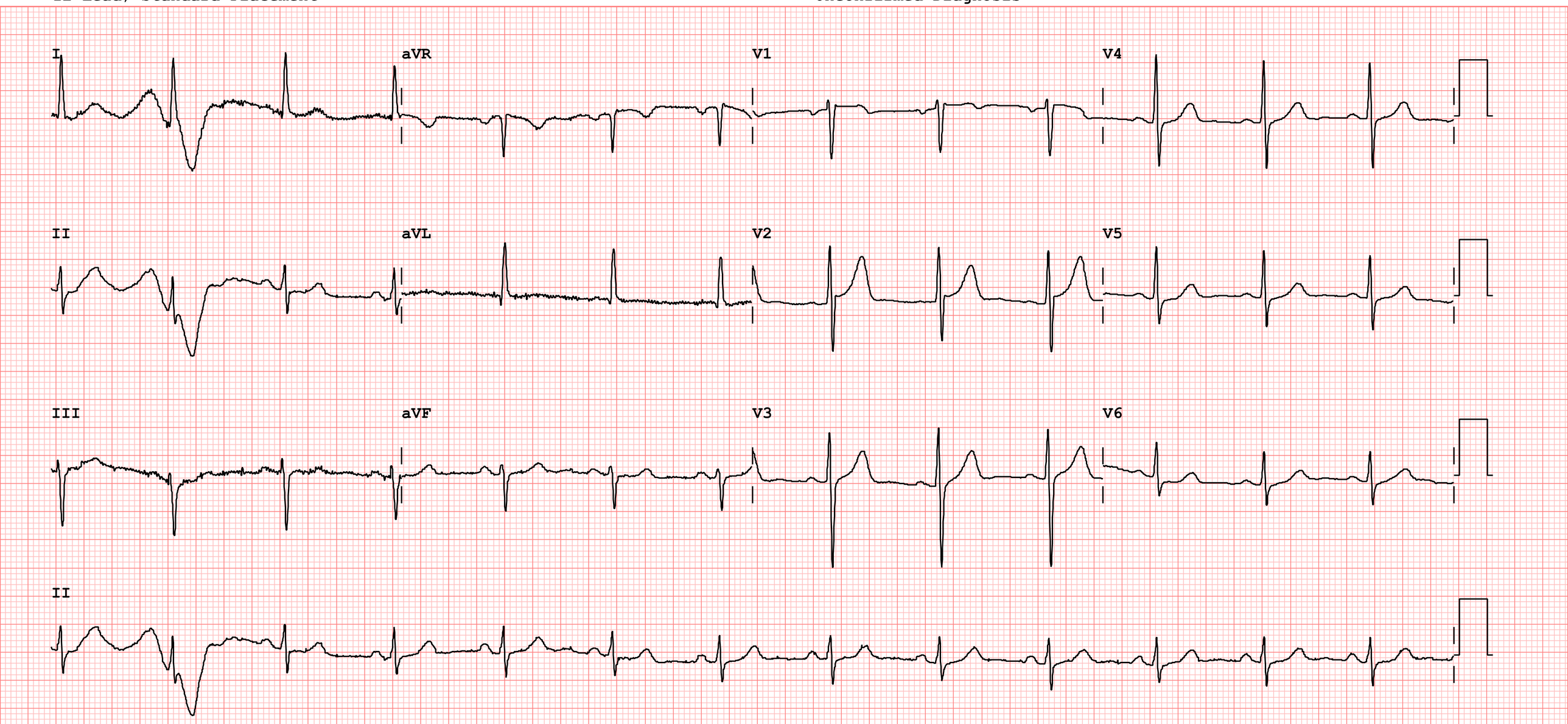
GADARLA VENKATREDDY 28/10/2020 17:20:06

66 Years Male SRINIVASA HEART CENTRE,HNK,WGL.

Rate	77	. SINUS RHYTHM	normal P axis, V-rate 50- 99
RR	779	. BORDERLINE LEFT AXIS DEVIATION	QRS axis (-15,-29)
PR	149	. ABNORMAL R-WAVE PROGRESSION, EARLY TRANSITION	QRS area>0 in V2
QRSD	79	. MINIMAL ST ELEVATION, ANTERIOR LEADS	ST >0.10mV, V1-V4
QT	351	. BASELINE WANDER IN LEAD(S) V1,V6	
QTcB	398		
QTcF	381		
--AXIS--			
P	70		
QRS	-23		
T	53		

- BORDERLINE ECG -

12 Lead; Standard Placement Unconfirmed Diagnosis



Device: Speed: 25 mm/sec Limb: 10 mm/mV Chest: 10.0 mm/mV F 60~ 0.15-150 Hz 100B CL? P?